Digestion and Absorption

- (i) Process of conversion of complex food substances to simple absorbable forms is called digestion.
- (ii) Intracellular: When the process of digestion occurs within the cell in the food vacuole.

Examples:

Protozoa, Porifera, Coelenterata and free living Platyhelminthes

- (iii) Extracellular: When the process of digestion occurs outside the cell, Examples: Coelenterates and phylum Platyhelminthes to phylum Chordata.
- (iv) Digestion in vertebrates occurs in the digestive tract or alimentary canal. The various parts involved in digestion can be broadly grouped in two groups –
- (1) Digestive tract or alimentary canal
- (2) Digestive glands

On the basis of the embryonic origin, the alimentary canal of vertebrates can be divided into three parts—

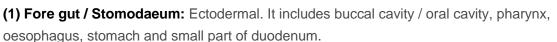

- (2) Mid gut/Mesodaeum: Endodermal. It includes small intestine, and large intestine.
- (3) Hind gut/Proctodaeum:

Ectodermal. It includes anal canal and anus.

Human Digestive System

The human digestive system is a complex series of organs and glands that processes food. It converts ingested food so that it can be assimilated by the organism. The human digestive system consists of following parts:-

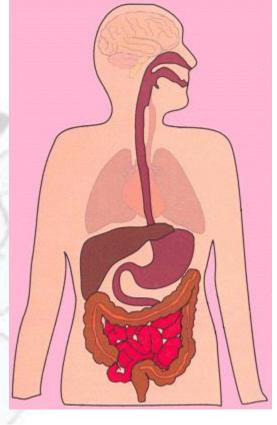

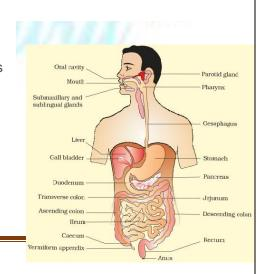

Mouth

Mouth is also known as the oral cavity or buccal cavity. It is the first portion of the alimentary canal. Food and saliva are received by mouth. Mouth has inner lining of mucous membrane epithelium.

Digestive Glands: -

(A) Salivary glands:-

- (i) These are the exocrine glands that produce saliva.
- (ii) These are the glands with ducts which also secrete amylase.
- (iii) Amylase is an enzyme that breaks down starch into maltose.

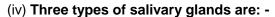

- 1) Parotid gland
- 2) Submandibular gland
- 3) Sublingual gland

(B) Gastric glands:-

- (i) The gastric glands (fundic gland) secrete acids and digestive enzymes.
- (ii) Secretion of gastric gland is called gastric juice.
- (iii) There are approximately 35 million gastric glands present in human stomach.

(C) Intestinal glands:-

- (i) Intestinal glands in maamals is a collective name for **crypts of Liberkuhn** (secretes alkaline enzymatic juice) and **Brunner's glands** (secrete mucous).
- (ii) Intestinal glands secrete intestinal juice or sucus entericus.

(D) Pancreas:-

- (i) Pancreas has two different kind of tissue- exocrine and endocrine.
- (ii) Pancreatic secretion is stimulated
- by **cholecystokinin** and **secretin** both.

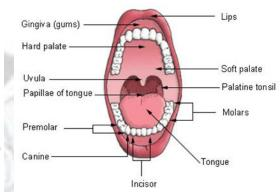

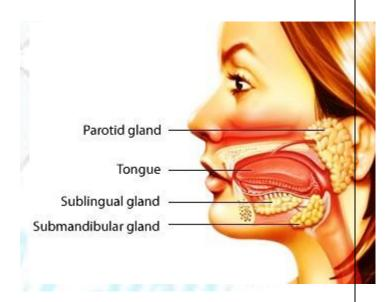

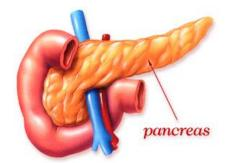

- (iii) Complete digestive juice is pancreatic juice as it contains amylolytic, lipolytic and proteolytic enzymes.
- (iv) It produces several important hormones like insulin, glucagon, somatostatin and pancreatic polypeptide.

(E) Liver:-

- (i) Liver is the **largest digestive gland of the body**, weighing about 1.2 to 1.5 Kg in an adult human.
- (ii) It is situated in the abdominal cavity, just below the diaphragm and has two lobes (small left and large right lobe).
- (iii) The liver has a wide range of functions to perform in the body:
- a) It detoxifies various metabolites
- b) It helps in protein synthesis.
- c) Various biochemical necessary for digestion are produced by liver.

Pharynx: -

It is the opening of oral and nasal cavities. It is classified as: -

- 1) Nasopharynx
- 2) Oropharynx
- 3) Laryngopharynx

Oesophagus: -

Oesophagus connects pharynx with stomach.

Opening of oesophagus is regulated by gastro-oesophageal sphincter.

Stomach: -

It is a J-shaped, muscular, hollow and dilated part of the digestive system. It is located between the oesophagus and the small intestine. It has 1 liter capacity. It secretes protein-digesting enzymes (proteases) and strong acids which aid in food digestion.

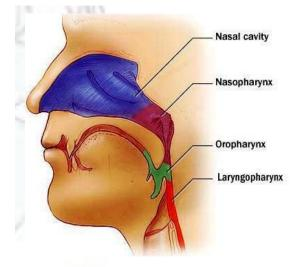

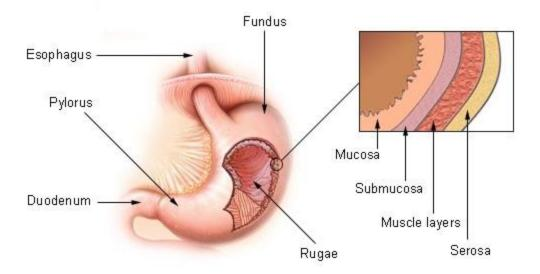

The stomach has three parts:

Cardiac: The part of the stomach into which oesophagus opens.

Fundus: It is the air filled portion of stomach.

Pyloric: The portion of the stomach that opens into the small intestine.

Small Intestine:-

(i) It is the part of the gastrointestinal tract that comes after the stomach and is followed by the large intestine.

- (ii) Small intestine distinguished into three parts:
- (a) **Duodenum:** It is 'U' shaped first part of the small intestine.
- (b) **Jejunum:** It is the longer, coiled middle portion.
- (c) **Ileum:** Ileum is the highly coiled posterior part of the small intestine.

Large Intestine: -

Large intestine consists of three parts:

- (a) Caecum: It is a small blind sac. Vermiform appendix is a finger-like blind tubular projection of caecum.
- **(b) Colon:** The Caecum opens into colon. Colon has three distinct parts-
- Ascending colon

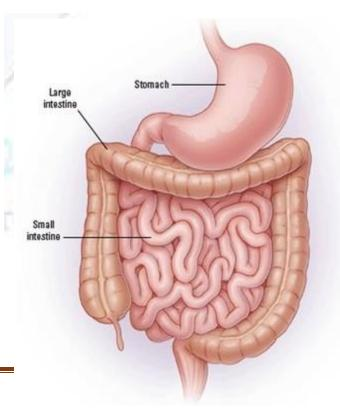

- Transverse colon
- Descending colon
- (c) Rectum: It is the final straight portion of the large intestine.

